Základy osteologie

Pánev a kosti zadní končetiny



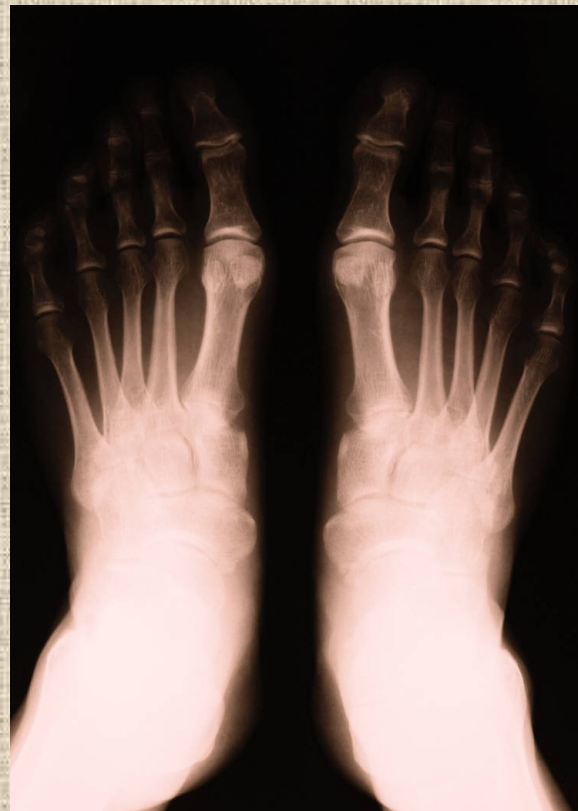

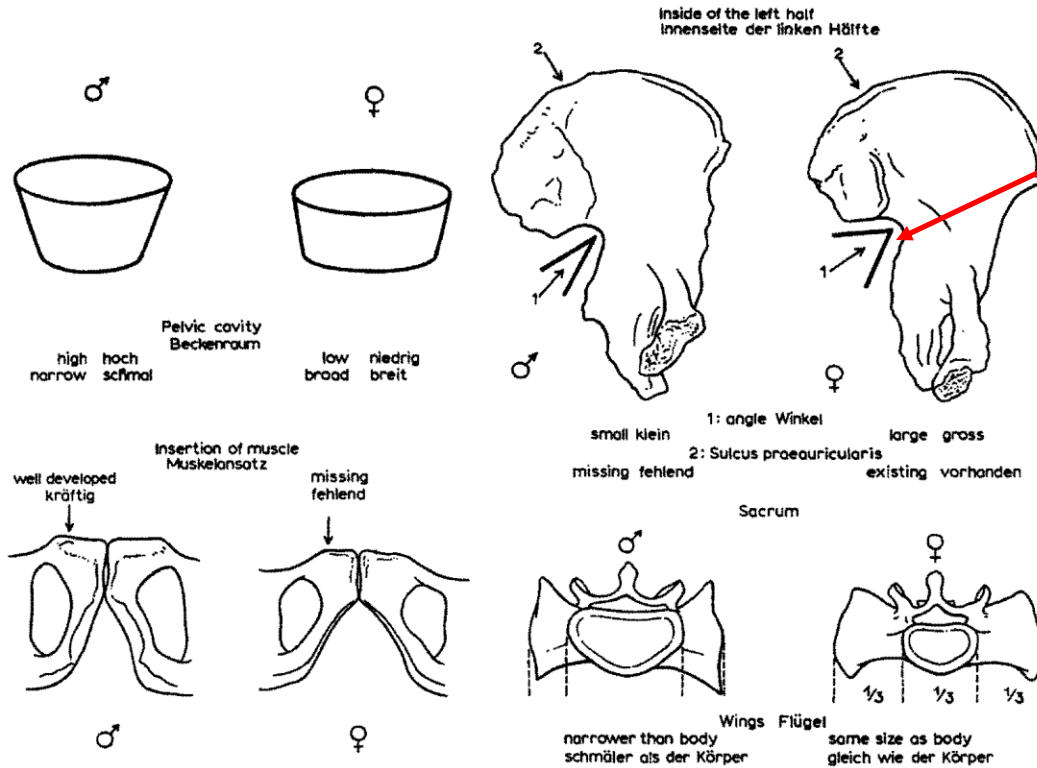

Incisura ischiadica major

Pohlavní rozdíly na pánvi člověka



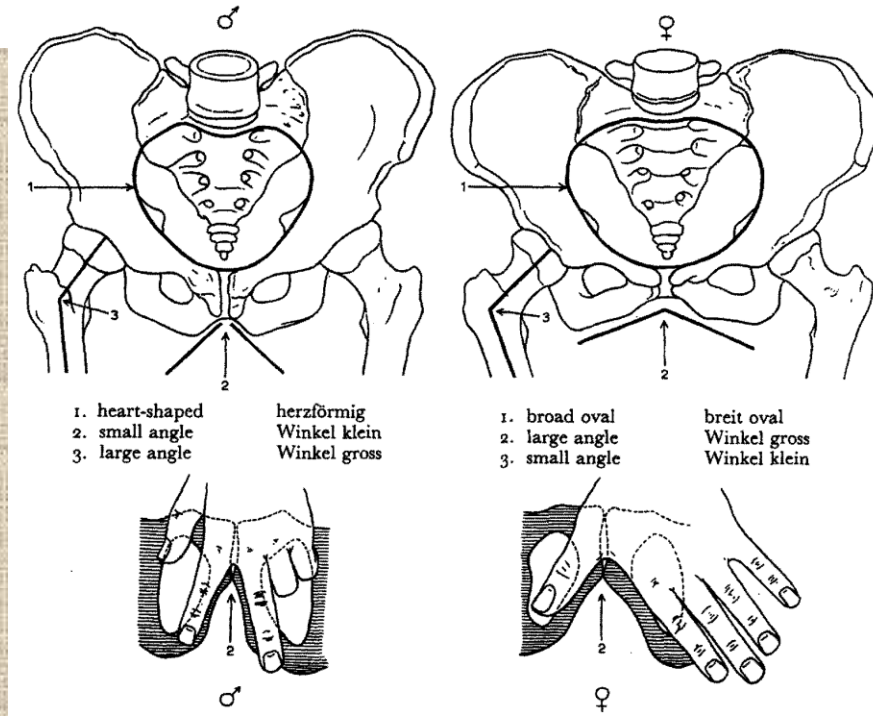

Pánve



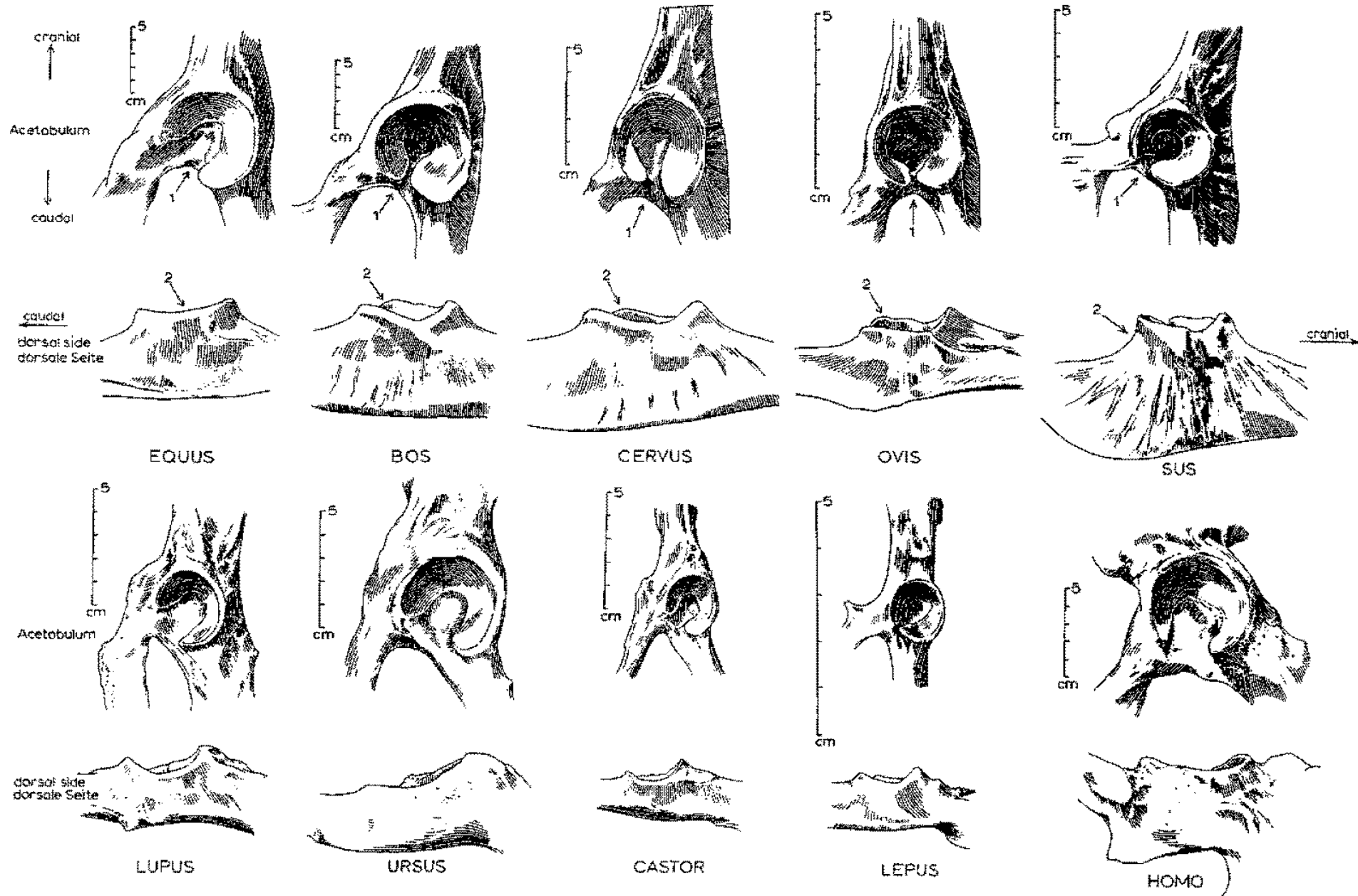

Stehenní kosti (*femur*)



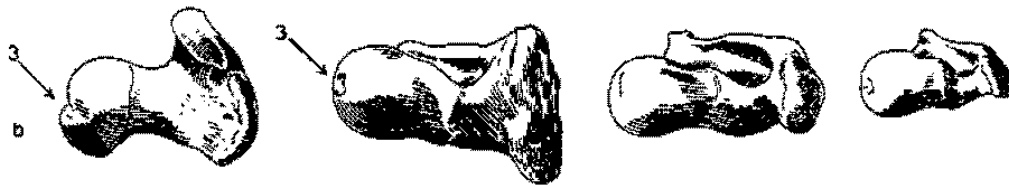

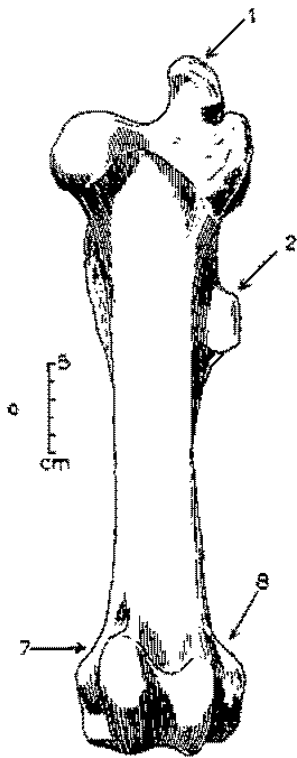

EQUUS



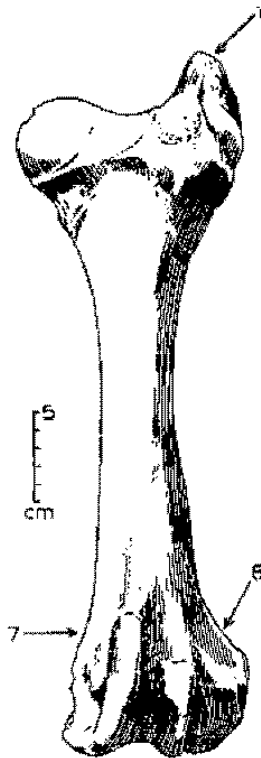

BOS



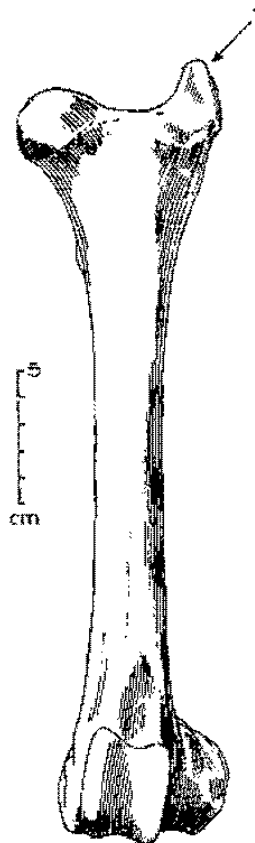

CERVUS



OVIS



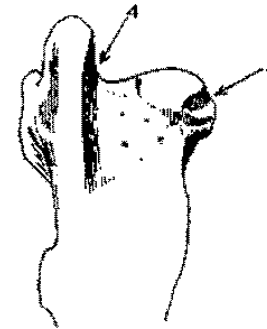

EQUUS



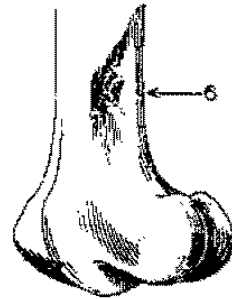

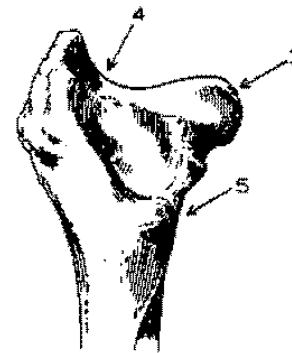

BOS



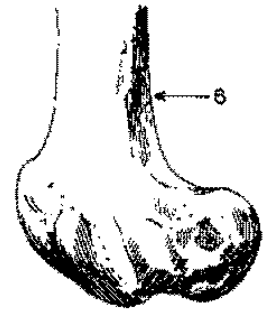

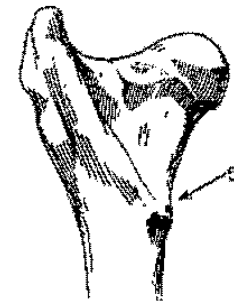

CERVUS

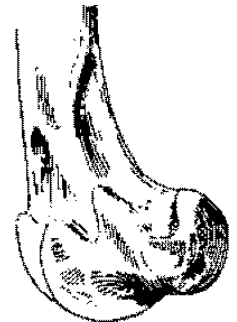

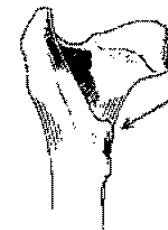

OVIS



Stehenní kosti (femur)

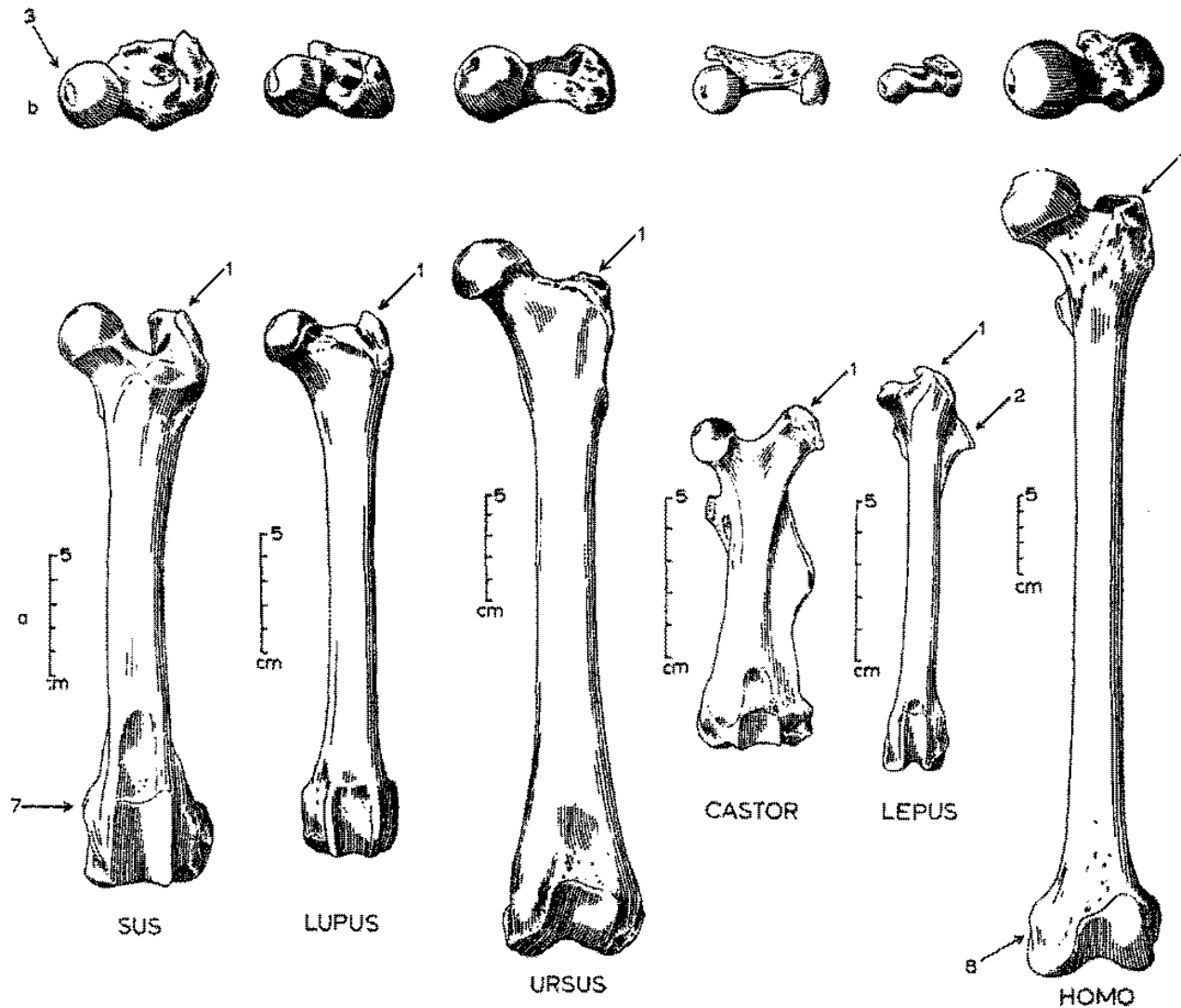

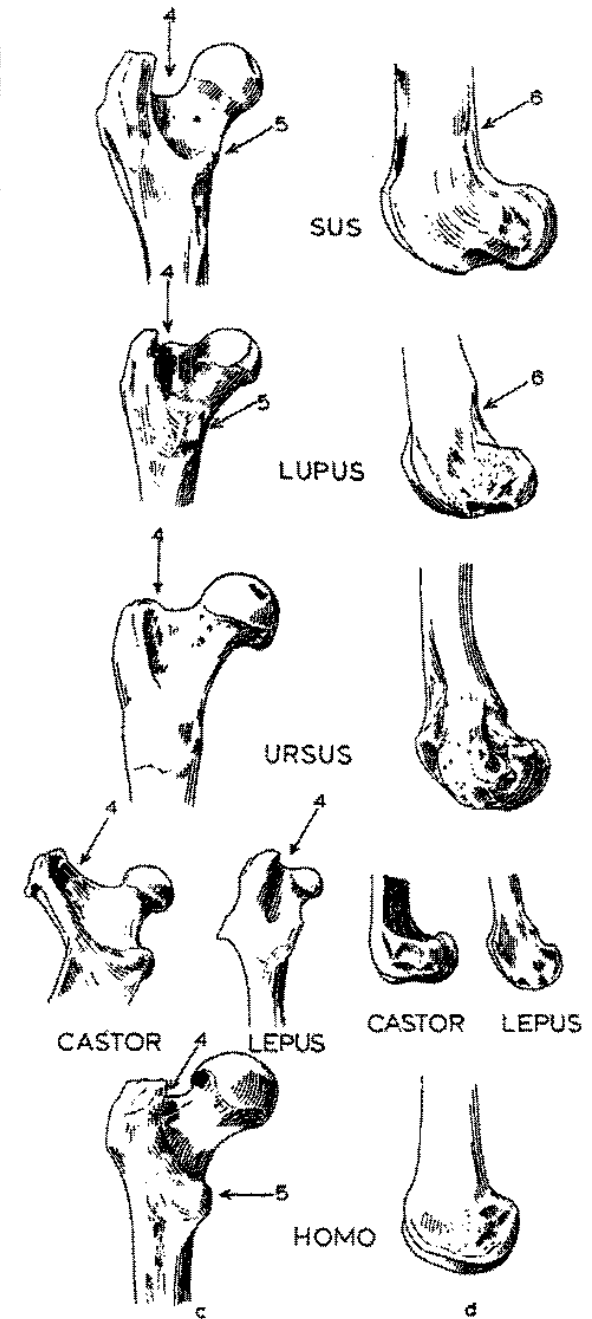

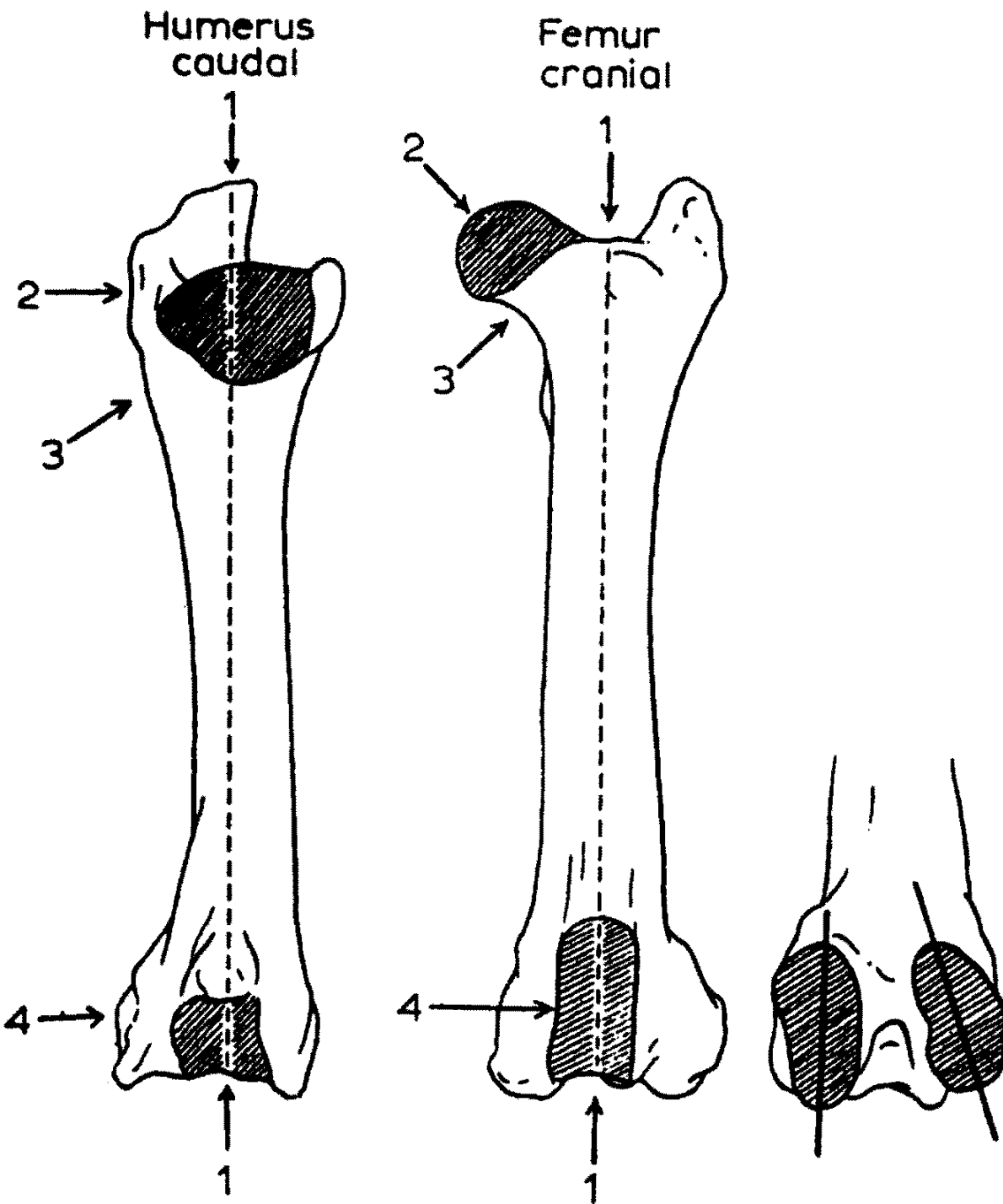

Jak rozeznat stehenní
a pažní kost



Češka (*patella*)



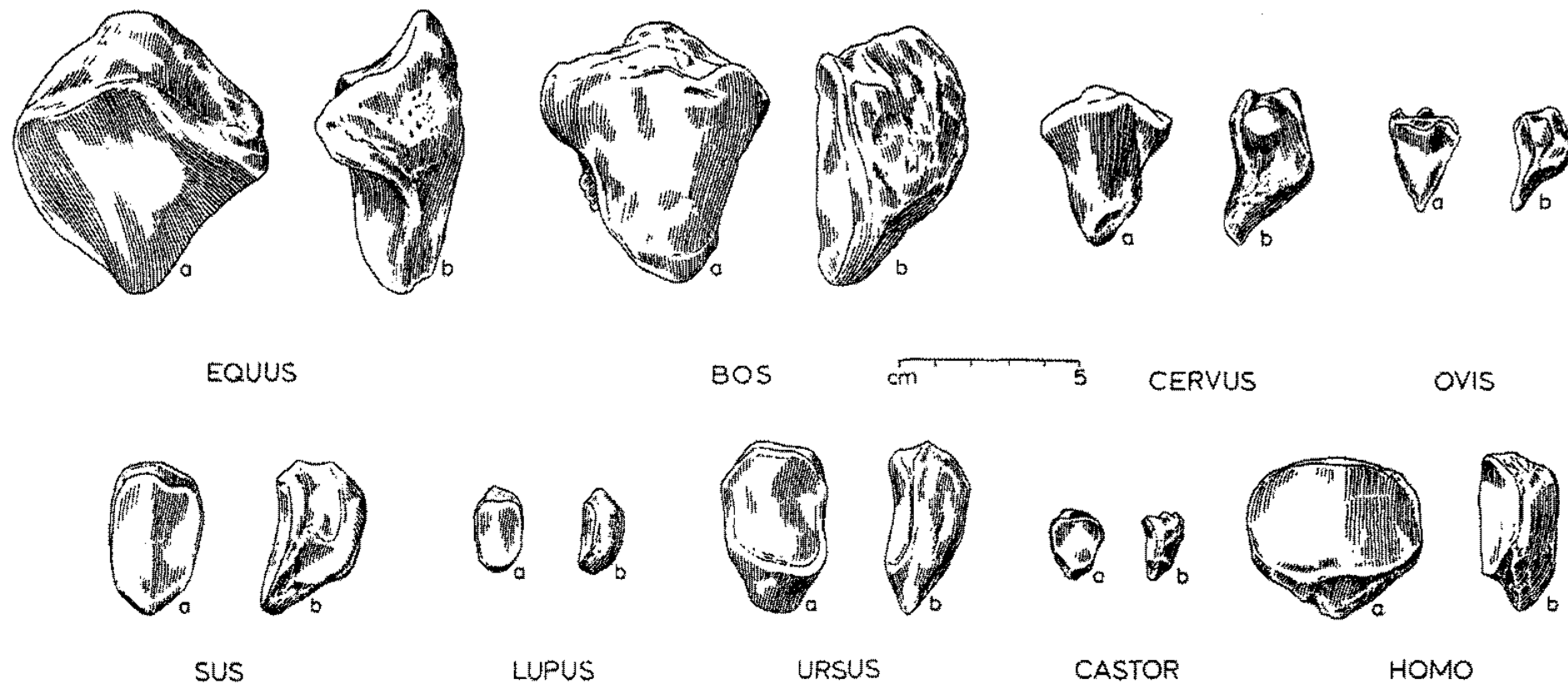

Holenní kosti (*tibie*)



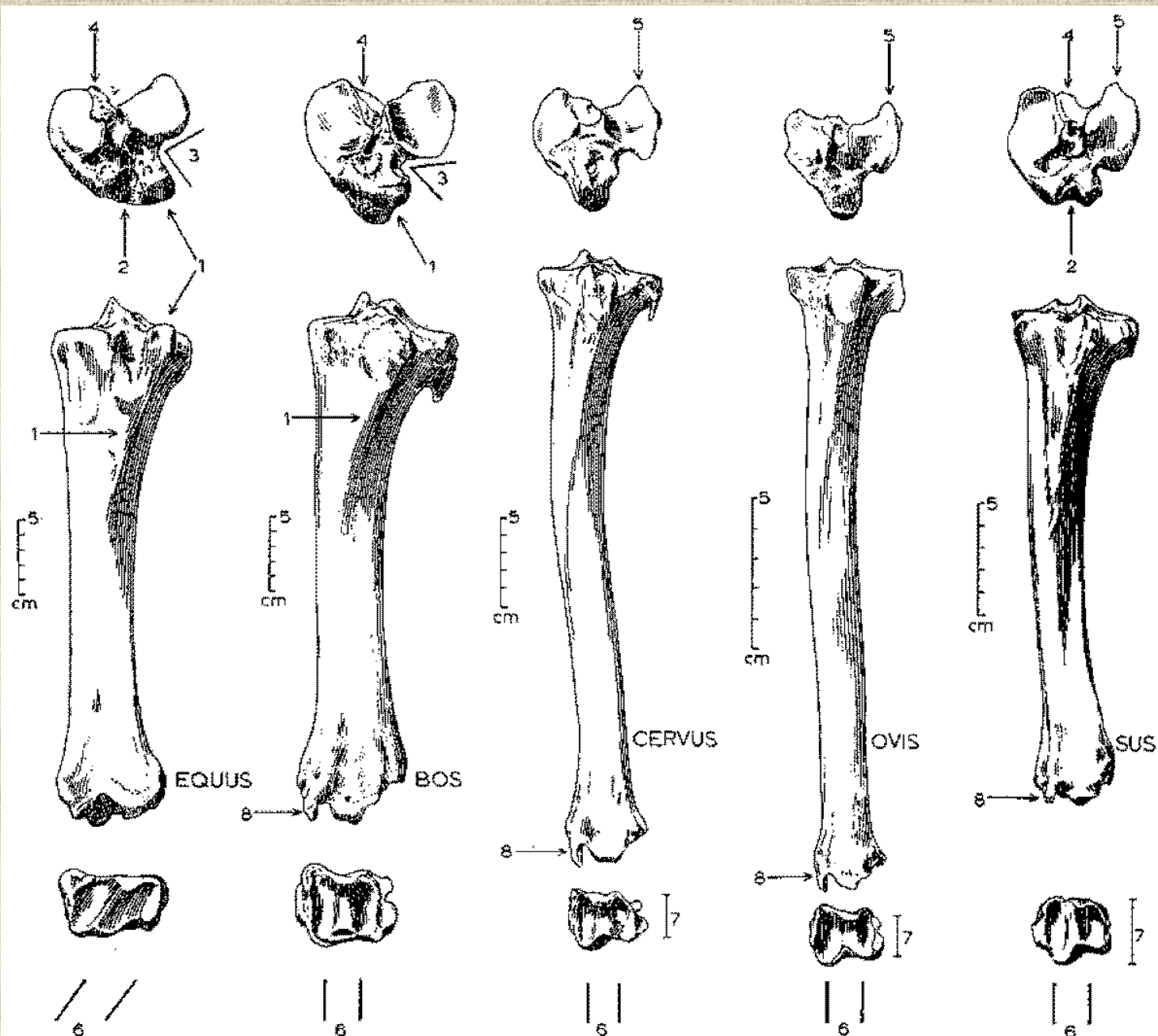

Holenní kosti (*tibie*)

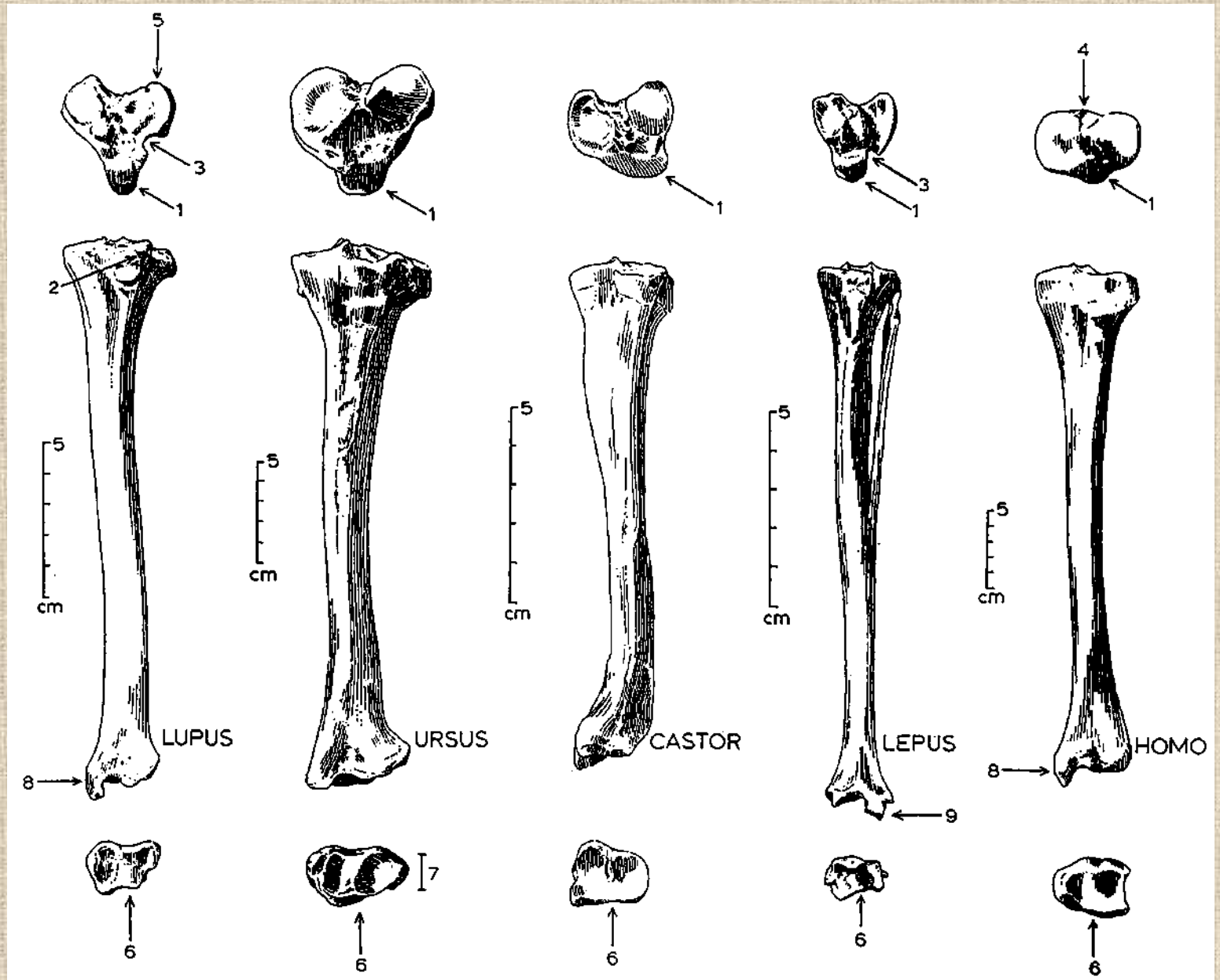

Lýtkové
kosti
(fibula)



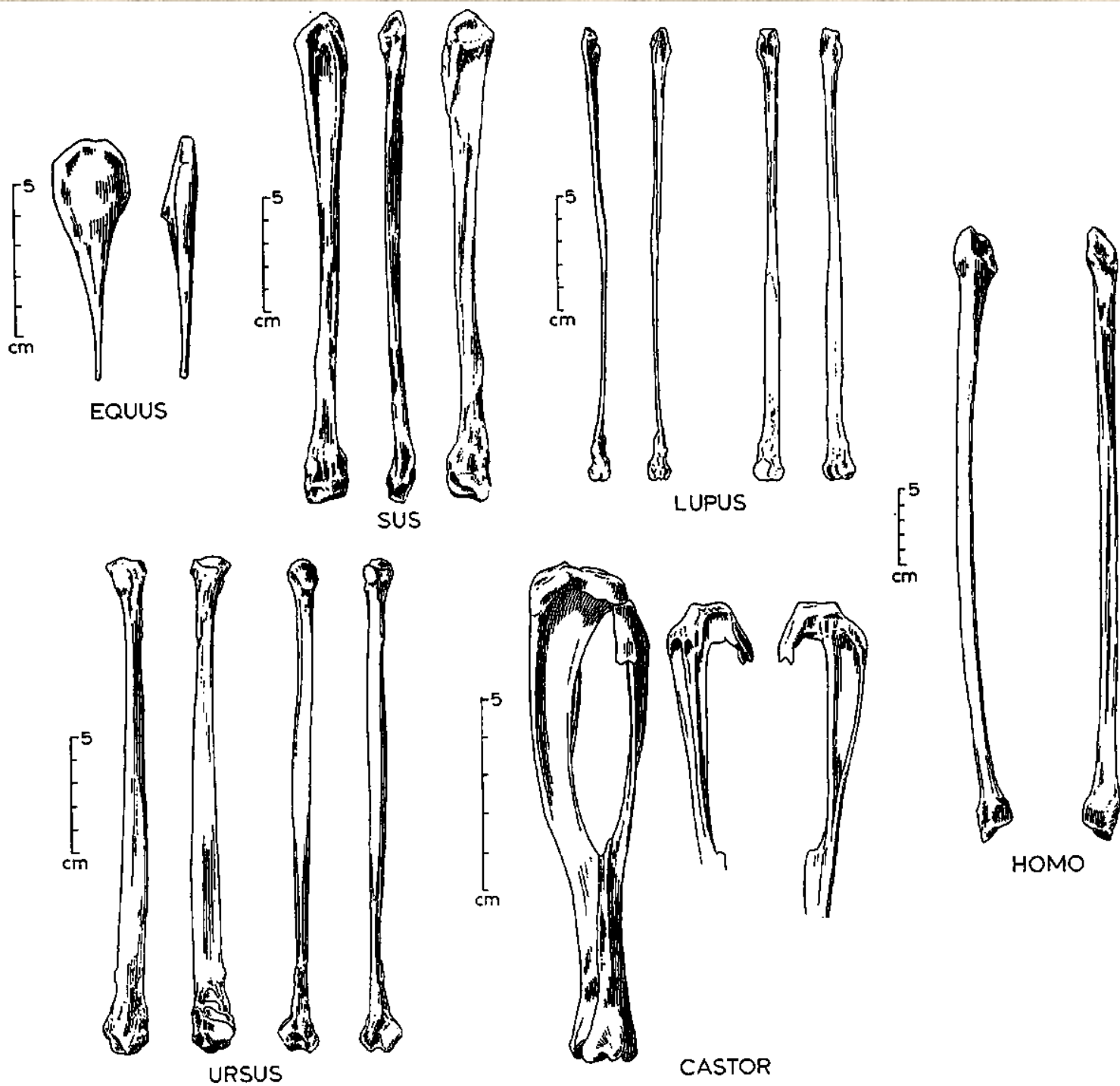

Kost patní (*calcaneus*)



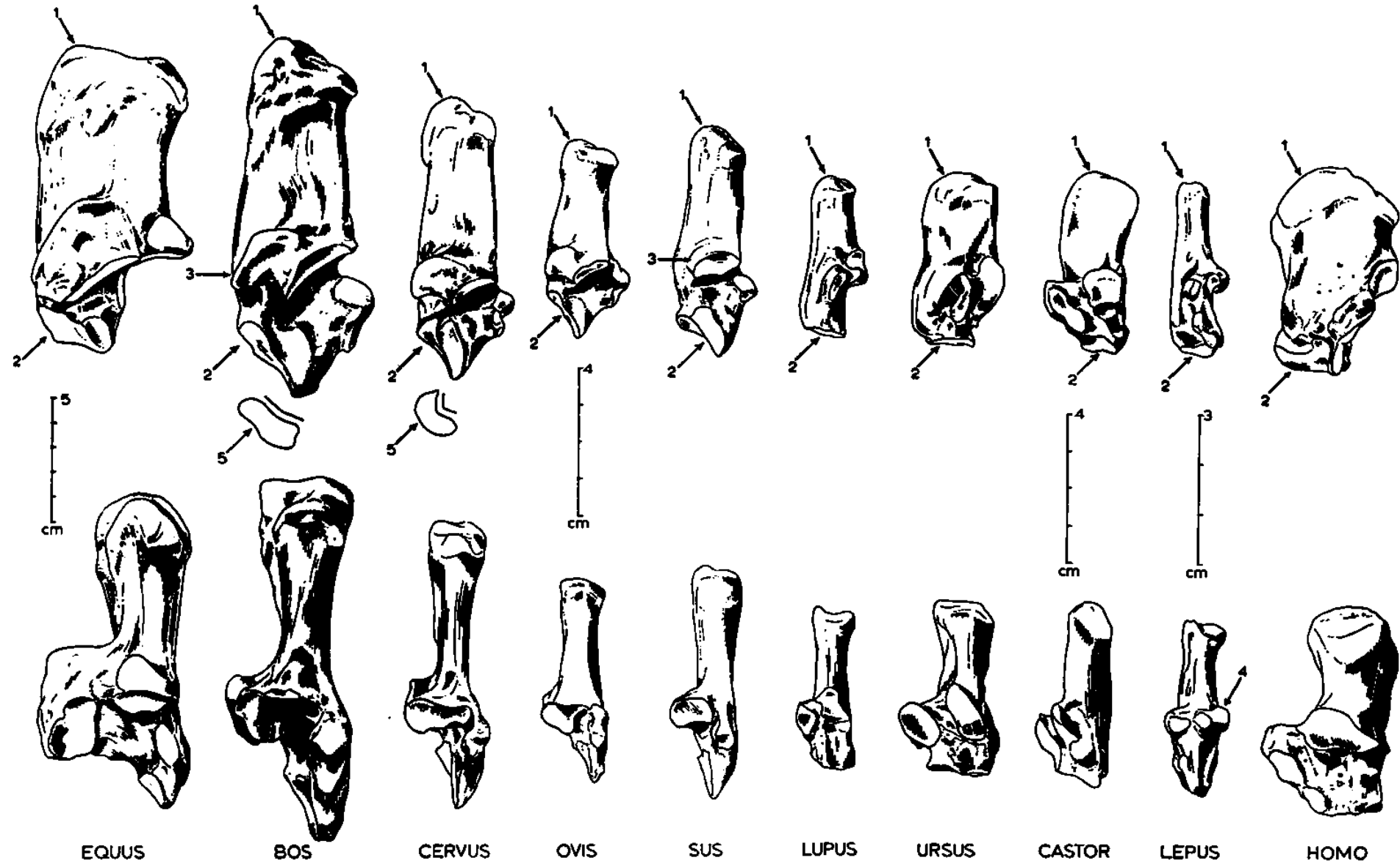

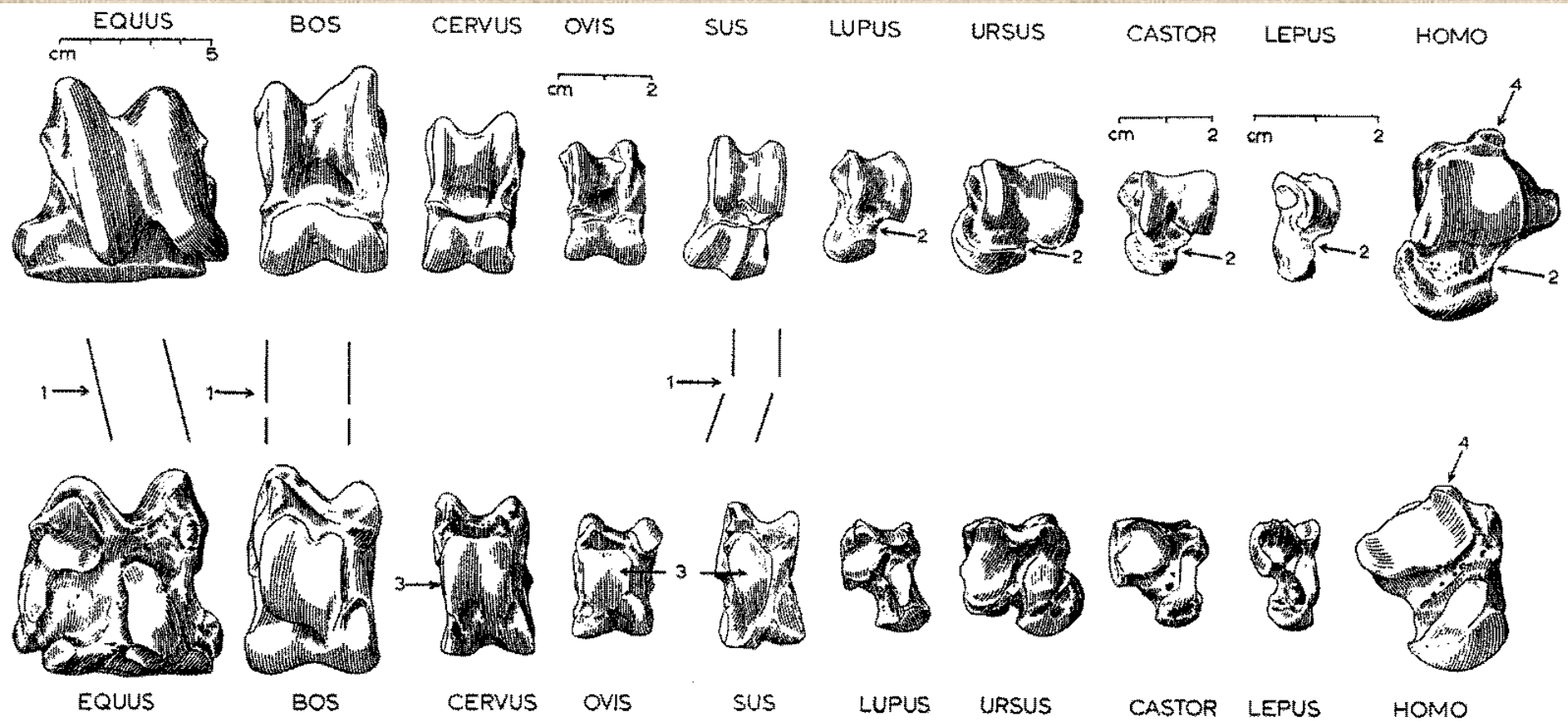

Kost hlezenní (*astragalus*)

Rozdíly mezi kostmi patními býložravců a masožravců



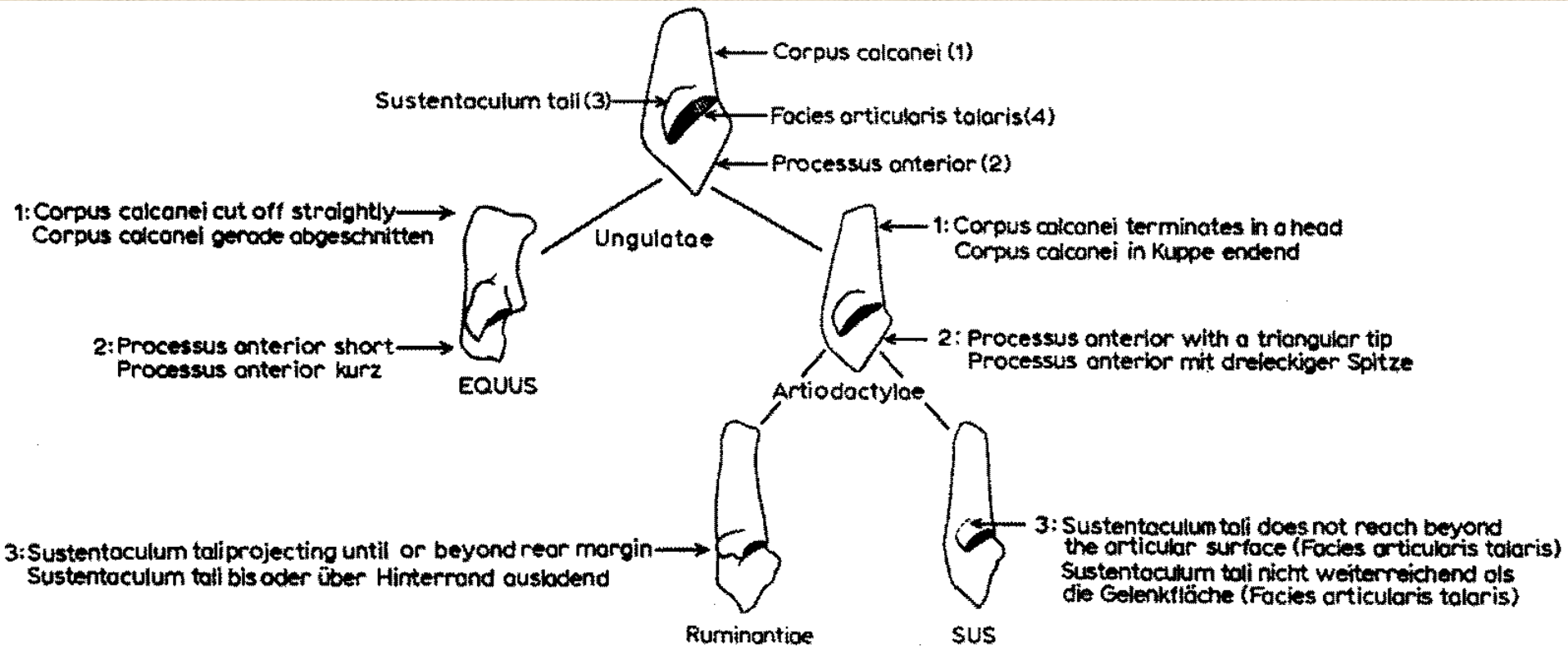

Rozdíl mezi záprstními a nártními kostmi



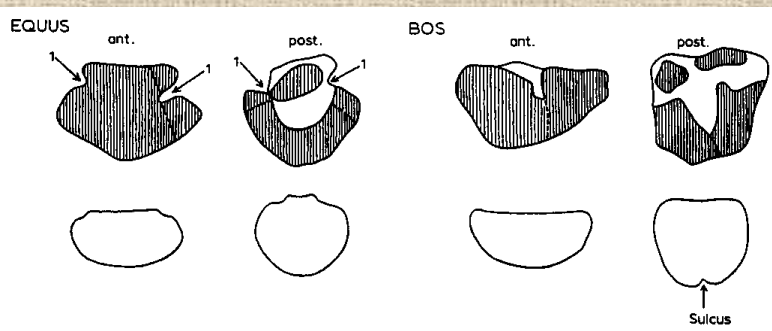

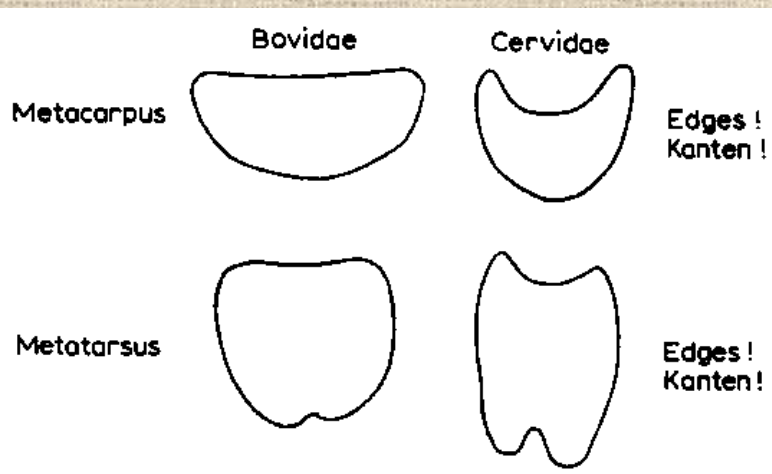

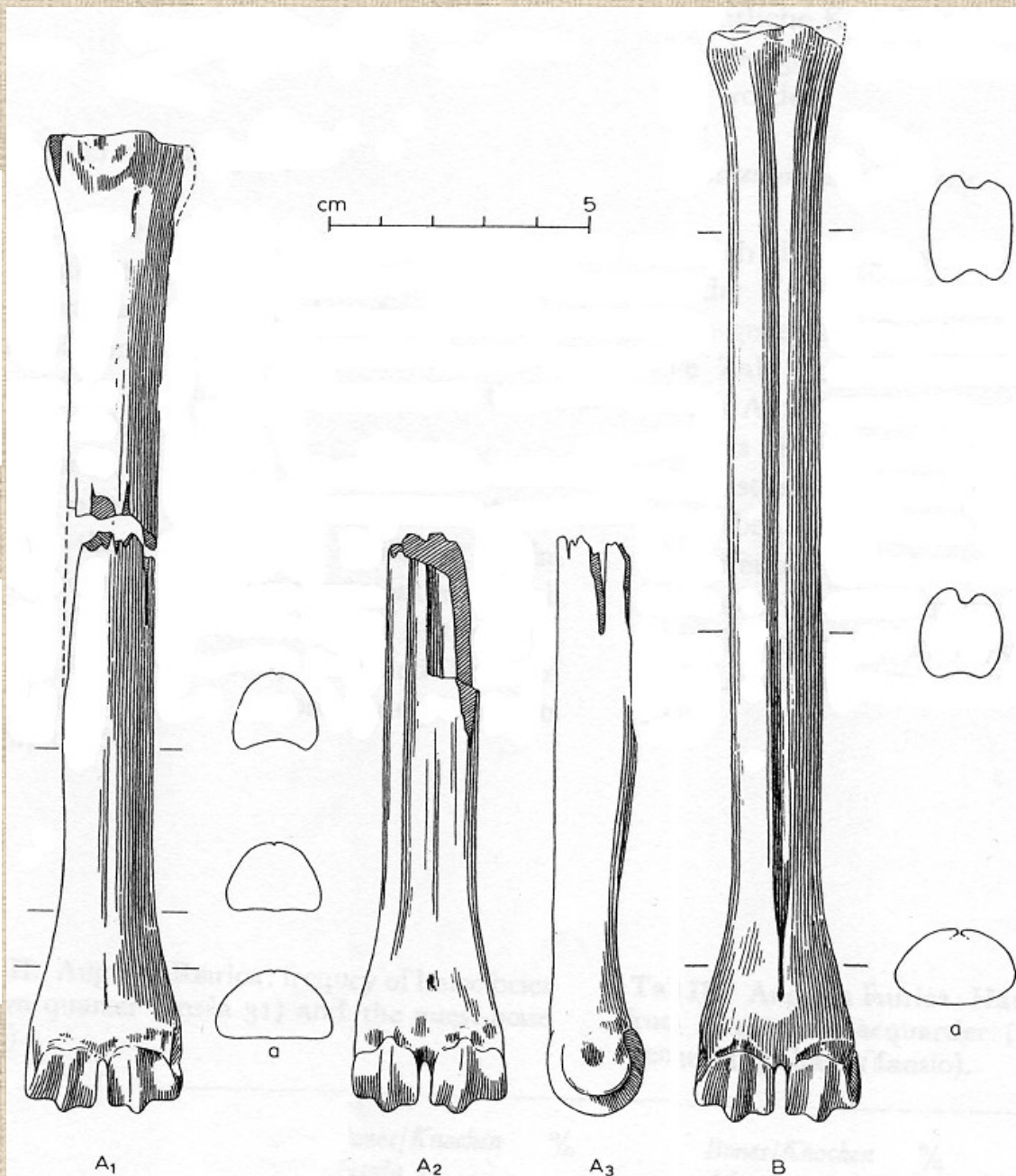

Nártní kost (*metatarsus*)



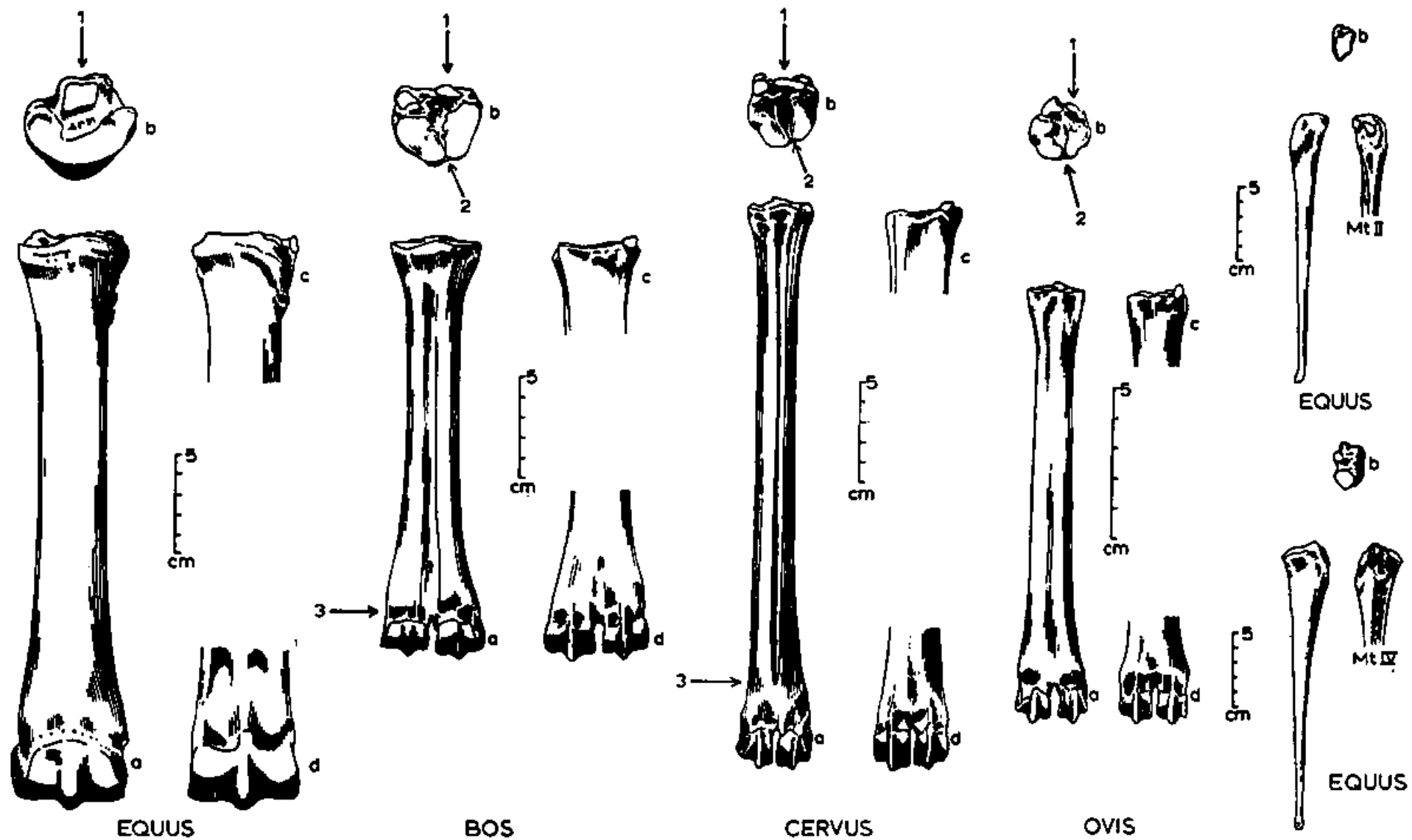

Nártní kost (*metatarsus*)

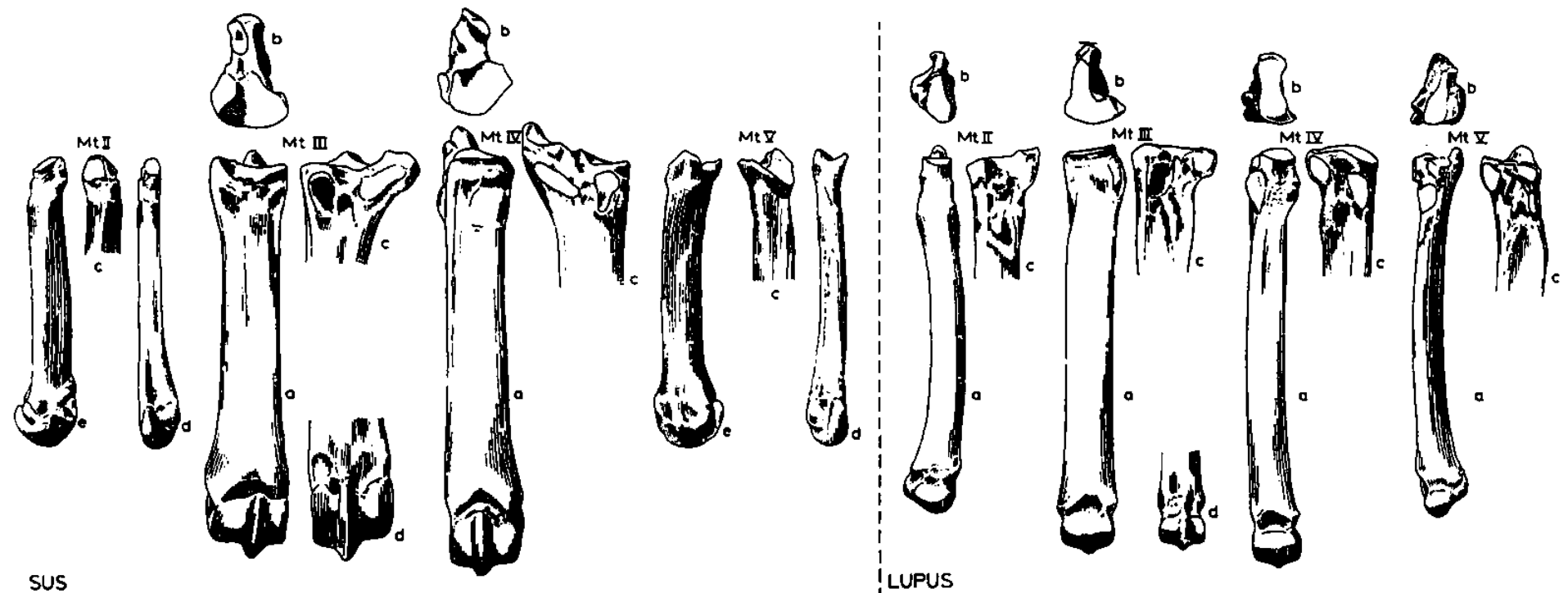

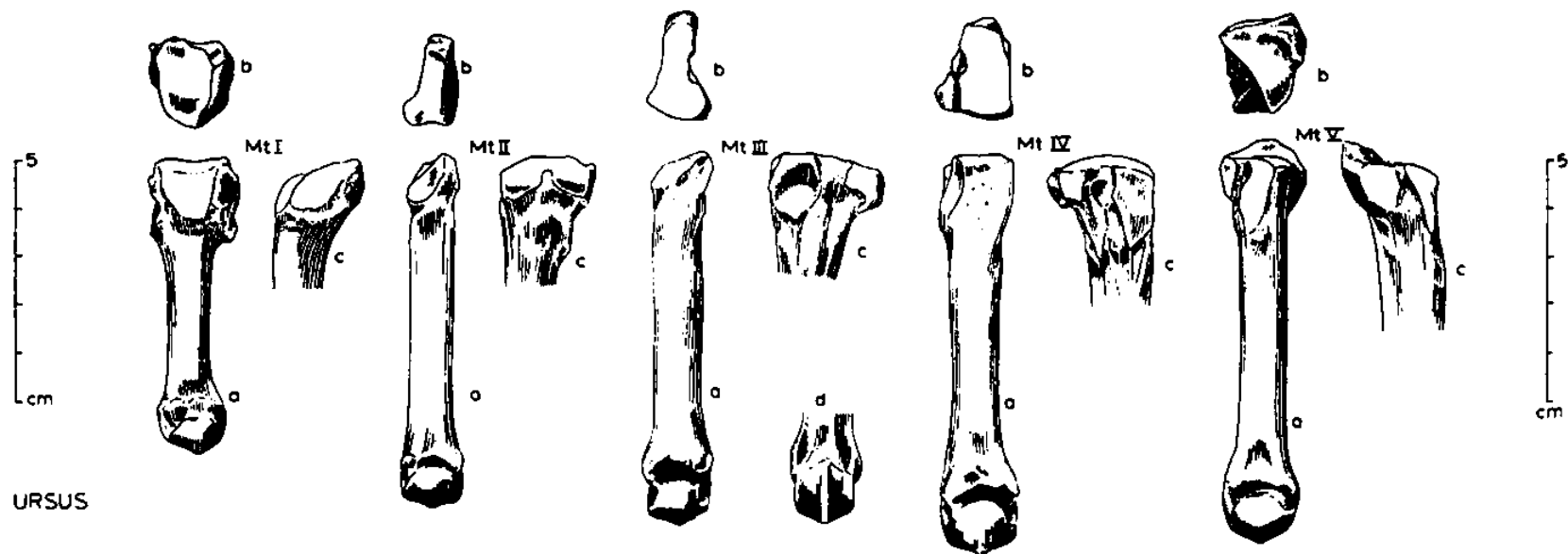

Nártní kost (*metatarsus*)

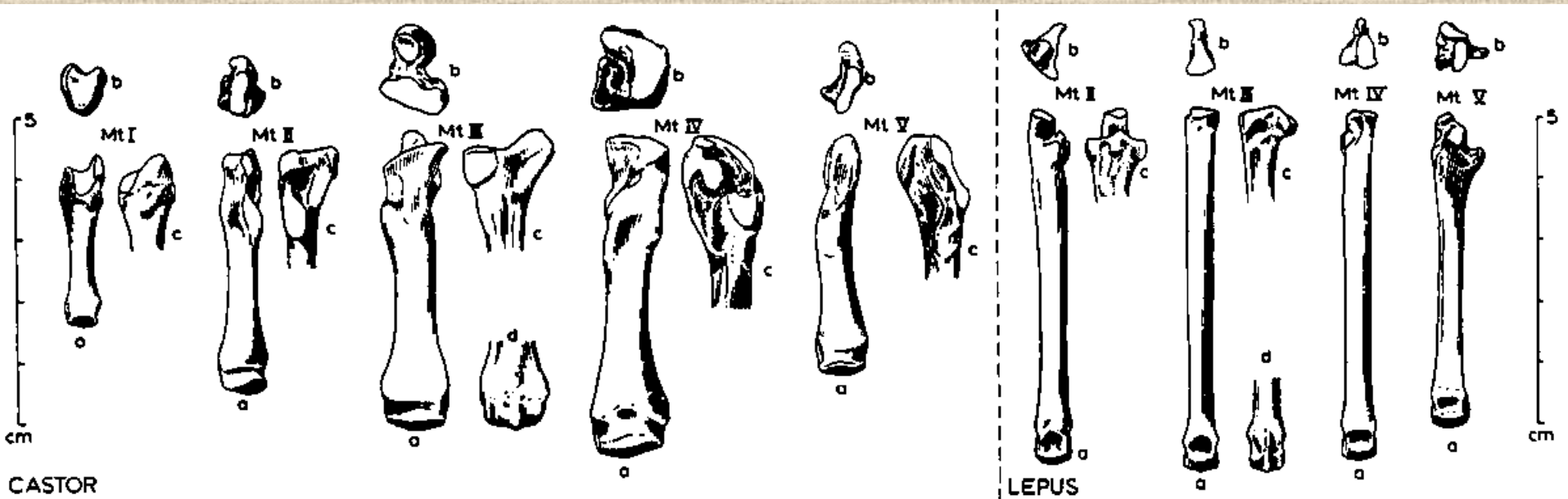

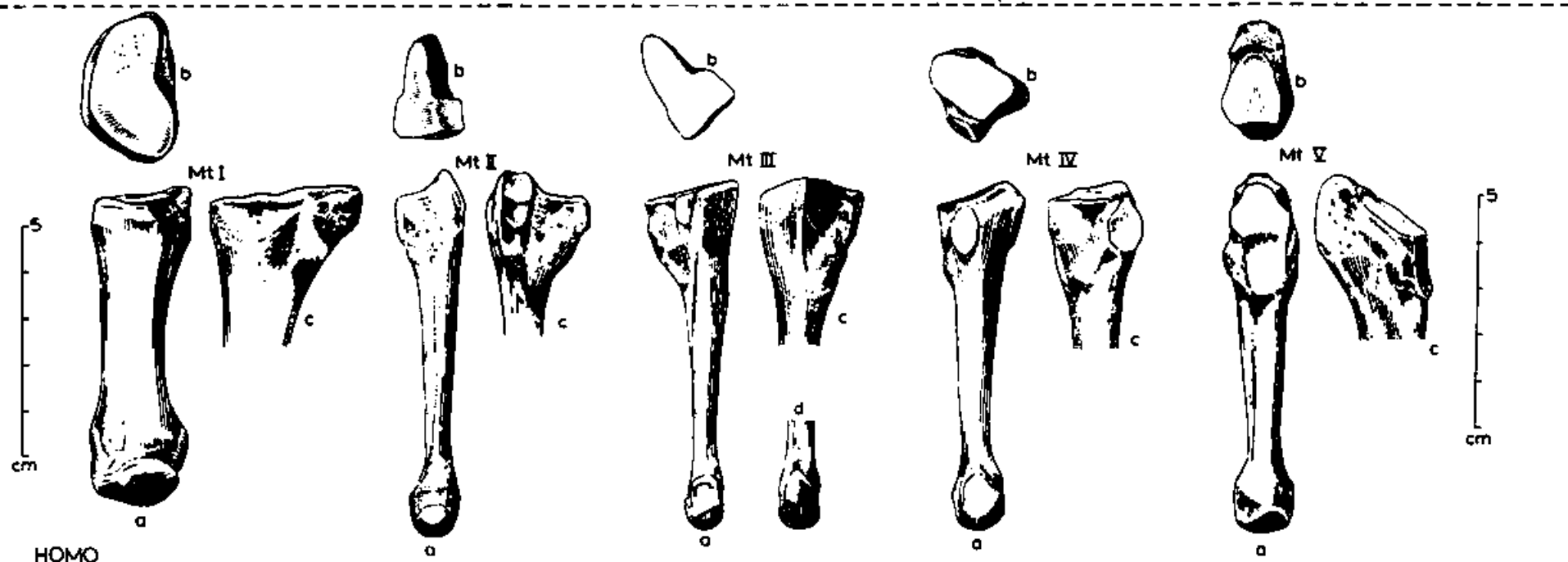

Ptačí kostra



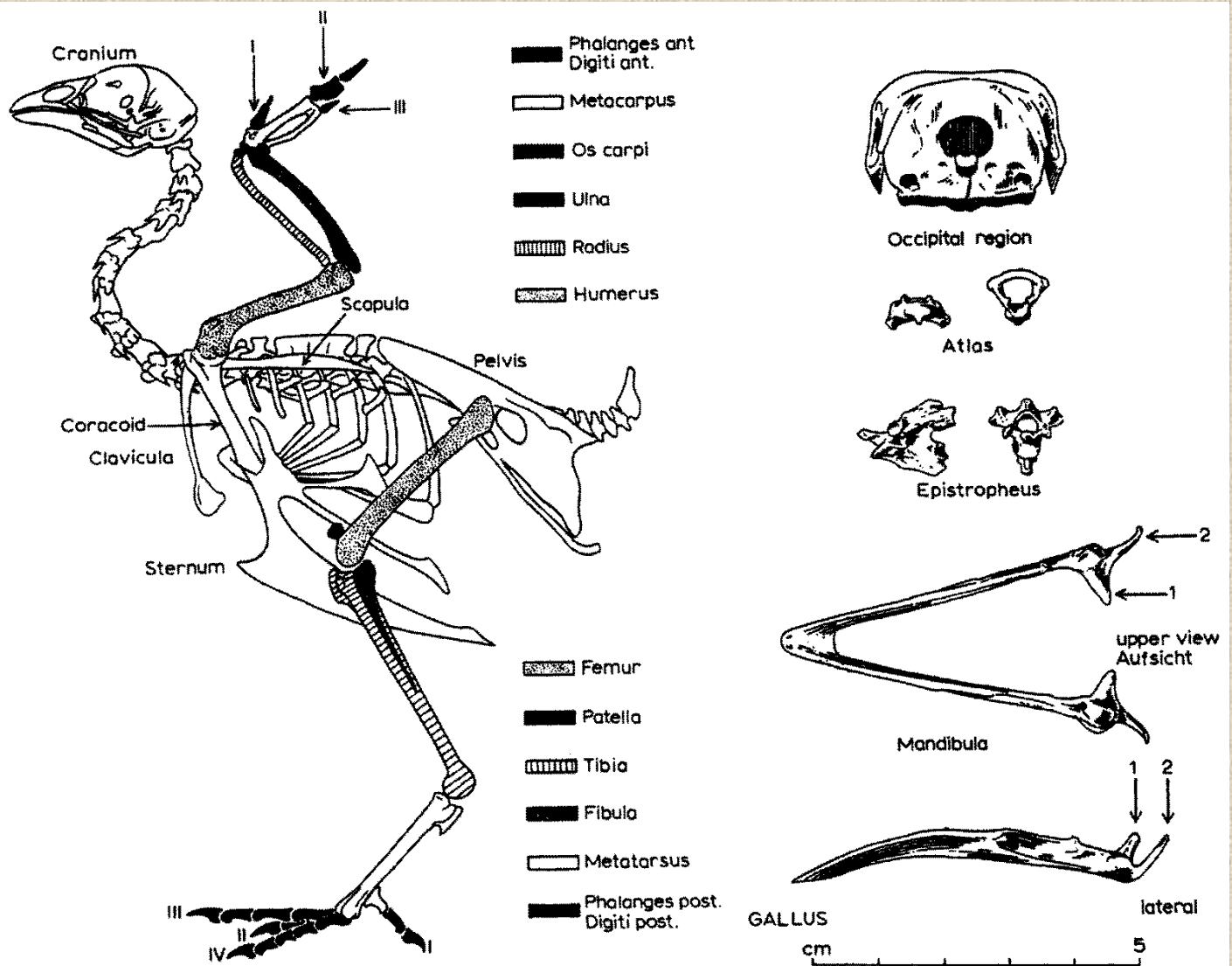

Kostra přední končetiny ptáka



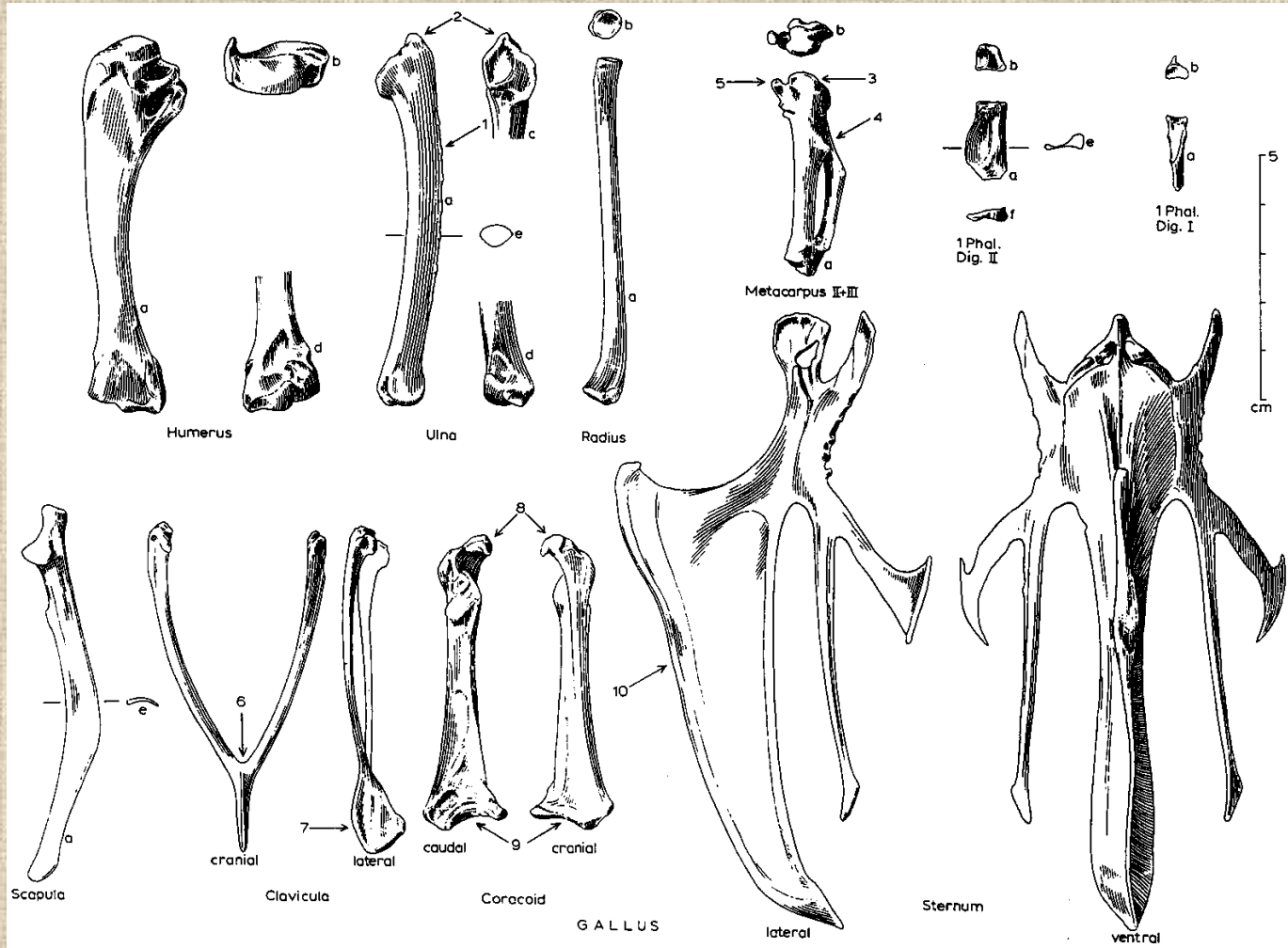

Kostra zadní končetiny ptáka



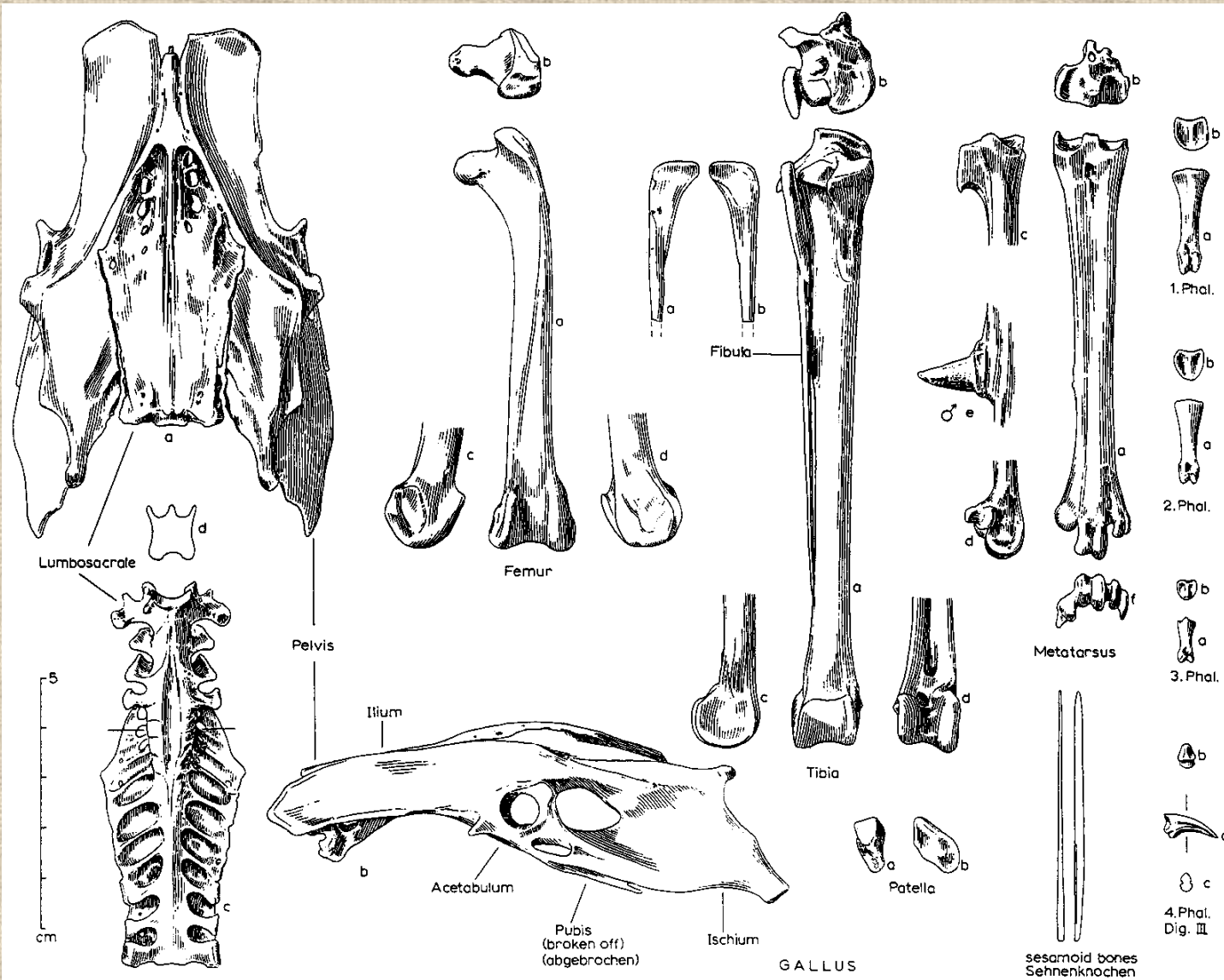

Rozdílná morfologie kostí různých druhů zvířat





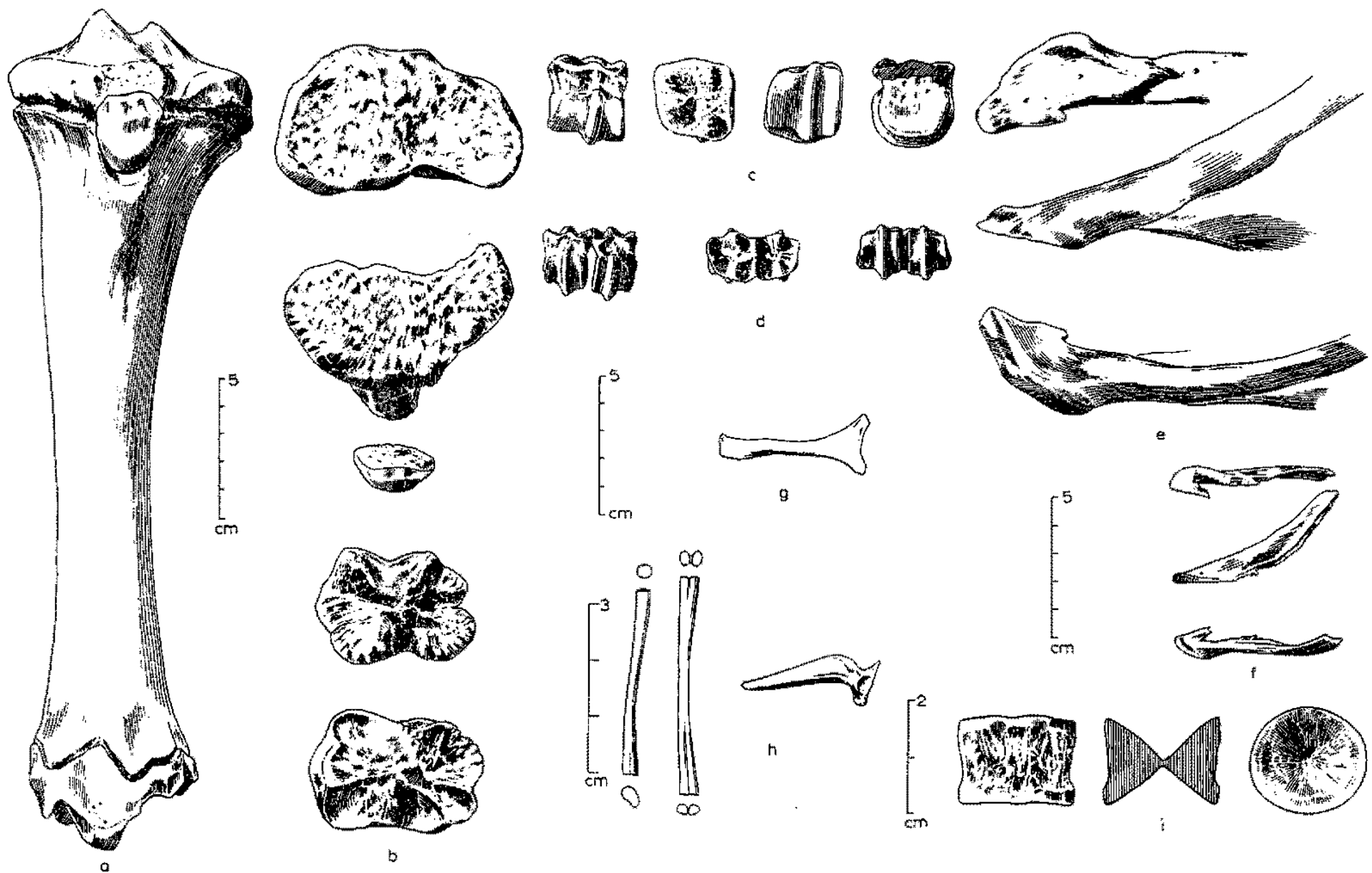

Děkuji za pozornost!